



SRO-MAIN CAMPUS
 401 BICENTENNIAL WAY
 SANTA ROSA CA 95403-
 2149
 Encounter Record

Hardeman, Edwin
 MRN: [REDACTED] DOB: [REDACTED] Sex: M
 Encounter date: 12/6/2007

Office Visit
 12/6/2007

Visit Information

Date & Time	Provider	Department	Encounter #
12/6/2007 10:30 AM	Ruffner-Statzer, Susan Marie (M.D.)	GASTROENTEROLOGY	870934165

Diagnoses

CIRRHOSIS OF LIVER - Primary
HEPATITIS C, CHRONIC
HYPERTENSION

Comments

sustained viral response
 post treatment for HCV

Encounter Messages

No messages in this encounter

Patient Secure Message

No messages in this encounter

Progress Notes

Progress Notes signed by Ruffner-Statzer, Susan Marie (M.D.) at 12/6/2007 10:58 AM

Version 1 of 1

Author: Ruffner-Statzer, Susan Marie (M.D.) Service: (none) Author Type: Physician
 Filed: 12/6/2007 11:02 AM Creation Time: 12/6/2007 10:38 AM Status: Signed
 Editor: Ruffner-Statzer, Susan Marie (M.D.) (Physician)

Edwin Hardeman is a 59 Y male with +HCV, genotype 2b and cirrhosis, Biopsy not done--splenomegaly & thrombocytopenia. Treated with pegasys 180mcg weekly + Ribavirin 4/day (800mg) starting 12/2/05-11/06. TMA negative 1/07, neg 7/07.

No alcohol x 3 years, feels well. busy

Most recent ultrasound **00588359 07/18/2007 08:45:54RPKX0101**

Document Text

ABDOMINAL ULTRASOUND

**** HISTORY **:**

Hepatoma screen.

**** FINDINGS **:**

There is cirrhotic appearing liver characterized by a coarse appearance to the hepatic parenchyma. There is normal portal vein antegrade flow. No focal abnormalities identified within the liver to suggest the presence of a hepatoma.



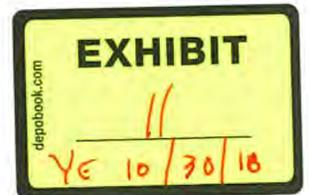

UNITED STATES DISTRICT COURT
 NORTHERN DISTRICT OF CALIFORNIA

TRIAL EXHIBIT 42

Case No. 3:16-cv-0525-VC

Date Entered _____

By _____
 Deputy Clerk



SRO-MAIN CAMPUS
401 BICENTENNIAL WAY
SANTA ROSA CA 95403-
2149
Encounter Record

Hardeman, Edwin
MRN: [REDACTED] DOB: [REDACTED] Sex: M
Encounter date: 12/6/2007

Progress Notes (continued)

Progress Notes signed by Ruffner-Statzer, Susan Marie (M.D.) at 12/6/2007 10:58 AM (continued)

Version 1 of 1

Several polyps are noted within the gallbladder the largest of which measures 9-mm in diameter. No gallstones are identified. The gallbladder is otherwise unremarkable.

There are bilateral renal cysts.

There is borderline splenomegaly with the spleen measuring 13.8 cm in length.

**** IMPRESSION **:**

Negative screening examination for the presence of a hepatoma. Cirrhotic appearing liver and borderline splenomegaly as noted.

O: NAD, AF, BP 122/76

Neck: supple, no adenop/thyromeg

Lungs: clear

COR: RRR no murmur, S3, S4

ABD: NABS, soft, No HSM, no ascites,

Skin: no jaundice, no c/c/e

ASSESSMENT:

Hepatitis C- sustained viral response

Cirrhosis- continue HCC surveillance

Antiviral therapy: completed-neg VL by TMA at 1 year post treatment

Hypertension- well controlled, f/u PCP

Plan:

F/u PCP regarding HTN

Lab & US - HCC surveillance ordered for Jan 08, f/u q 6 months.